













Leukemia Cutis Secondary to Chronic Lymphocytic Leukemia

Pearls

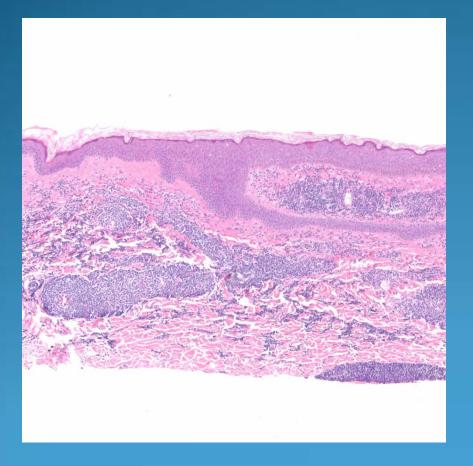

 Dense lymphocytic infiltrate, usually extending into deep dermis

Monomorphic cells
Clinical-pathologic correlation

Confirm with IHC-CD5
 often co-expressed in
 CLL cases